

Repositório Institucional da Universidade de Brasília

repositorio.unb.br



Este artigo está licenciado sob uma licença Creative Commons Atribuição-NãoComercial 4.0 Internacional.

Você tem direito de:

Compartilhar — copiar e redistribuir o material em qualquer suporte ou formato.

Adaptar — remixar, transformar, e criar a partir do material.

De acordo com os termos seguintes:

Atribuição — Você deve dar o <u>crédito apropriado</u>, prover um link para a licença e <u>indicar se</u> <u>mudanças foram feitas</u>. Você deve fazê-lo em qualquer circunstância razoável, mas de maneira alguma que sugira ao licenciante a apoiar você ou o seu uso

Não Comercial — Você não pode usar o material para fins comerciais.

Sem restrições adicionais — Você não pode aplicar termos jurídicos ou <u>medidas de caráter</u> **tecnológico** que restrinjam legalmente outros de fazerem algo que a licença permita.



This article is licensed under a Creative Commons Attribution-NonCommercial 4.0 International License.

You are free to:

Share — copy and redistribute the material in any medium or format.

Adapt — remix, transform, and build upon the material.

Under the following terms:

Attribution — You must give <u>appropriate credit</u>, provide a link to the license, and <u>indicate if changes were made</u>. You may do so in any reasonable manner, but not in any way that suggests the licensor endorses you or your use.

NonCommercial — You may not use the material for **commercial purposes**.

No additional restrictions — You may not apply legal terms or technological measures that legally restrict others from doing anything the license permits.

Analysis of the tensile strength on the healing of the abdominal wall of rats treated with infliximab¹

Análise da força tênsil na cicatrização da parede abdominal de ratos tratados com infliximabe

João Vieira Lopes^I, Luís Alberto Mendonça de Freitas^{II}, Ravi Dias Marques^{III}, Anamélia Lorenzetti Bocca^{IV}, João Batista de Sousa^{IV}, Paulo Gonçalves de Oliveira^{IV}

- ¹ Affiliate Professor, Medical School, University of Brasilia, Brazil.
- ¹¹ Affiliate Professor, Teaching and Research Foundation in Health Sciences, Federal District General Health Office, Brasilia, Brazil.
- III Graduation student, Medical School, University of Brasilia, Brazil.
- IV Associate Professor, Medical School, University of Brasilia, Brazil.

ABSTRACT

Purpose: To evaluate the effects of infliximab, a murine/human chimeric monoclonal antibody, on the tensile strength of abdominal wall surgical wounds. Methods: Sixty Wistar healthy male rats with initial body weight between 215 and 390 g and 60 and 90 days of age were randomly assigned into two groups, E (Experimental) and C (Control) with 30 animals each. Group E animals received a single subcutaneous dose of 5mg/Kg of infliximab, and Group C animals received equivalent subcutaneous volume of a solution of 0.9% NaCl. After 48h, animals from both groups were submitted to a 4 cm median incision in the abdominal wall, including all layers that had been reconstituted with continuous suture of the aponeurotic muscle and skin, with 5.0 nylon thread. Then, Group E animals were separated by simple allotment into three subgroups named E3, E7 and E14 with ten animals each, and those from group C into C3, C7, C14 and were submitted, respectively, the reoperation and euthanasia at the third, seventh and fourteenth postoperative day. The anterior abdominal wall, which was resected during reoperation, was cut with No 15 scalpel lamina perpendicularly to the surgical wound. Each specimen, in the form of a 6 cm x 2 cm strip, was fixed by the extremity so that the suture line was equidistant from the fixation points of the dynamometer, in order to undergo the tensile strength test. The dynamometer, which was gauged for each series of measures, was calibrated to apply velocity to the 25 mm/min rupture test; the rupture value was expressed in N (Newton). Prior to euthanasia, the abdominal vena cava was identified and punctured in order to collect blood for TNF-α dosage. Results: The mean tensile strength found for animals from subgroups E3, E7, E14, C3, C7, C14 were, respectively, 16.03, 18.69, 27.01, 28.40, 27.22, 29.15 and 24.30 N. In the results of the multiple comparisons tests, significant differences (p<0.05) was found between subgroups E3 and E7 compared with C3, C7 and C14. Conclusion: The infliximab interfered in the healing of the abdominal wall wound decreasing the rupture strength in the inflammatory and proliferative phases.

Key words: Antibodies, Monoclonal. Abdominal Wall. Wound Healing. Rats.

RESUMO

Objetivo: Avaliar os efeitos do infliximabe, anticorpo monoclonal quimérico humano-murino, sobre a força tênsil da ferida operatória abdominal. Métodos: Sessenta ratos, linhagem Wistar, machos, sadios, com peso corporal inicial entre 215 e 390 g e 60 e 90 dias de vida foram distribuídos aleatoriamente em dois grupos, E (Experimental) e C (Controle) com 30 animais cada. Os animais do grupo E receberam por via subcutânea, dose única, de 5mg/Kg de infliximabe, via subcutânea e os animais do grupo C receberam, volume equivalente, de solução de NaCl a 0,9%, via subcutânea. Depois de 48h os animais de ambos os grupos foram submetidos à incisão mediana na parede abdominal com 4 cm de extensão incluindo todos os planos que foram reconstituídos com sutura contínua músculo aponeurótica e pele, separadamente, com fio de nylon 5.0. A seguir os animais grupo E foram separados por sorteio simples em três subgrupos denominados E3, E7 e E14 com dez animais e os do grupo C em C3, C7 e C14 e foram submetidos, respectivamente, à reoperação e eutanásia no terceiro, sétimo e 14º dia pós-operatório. A parede abdominal anterior, ressecada dos animais durante a reoperação, foi cortada, com lamina de bisturi nº 15, perpendicularmente à ferida operatória. Cada espécime, em forma de fita, com 6 cm por 2 cm, foi preso pela extremidade de modo que a linha de sutura ficasse equidistante dos pontos de fixação do dinamômetro e realizado o teste de resistência tensil. O dinamômetro, aferido a cada série de medidas, foi calibrado para aplicar velocidade do teste de ruptura de 25 mm/min e o valor de ruptura foi expresso em N (Newtons) Antes da eutanásia a veia cava abdominal foi identificada e puncionada para retirada de sangue para dosagem de TNF-α. Resultados: A média da força tensil encontrada para os animais dos subgrupos E3, E7, E14, C3, C7 e C14 foram, respectivamente, 16,03; 18,69; 27,01; 28,40; 27,22; 29,15 e 24,30 N. Nos resultados dos testes de múltiplas comparações foram encontradas diferenças significantes (p<0,05) entre os subgrupos E3 e E7 quando comparados com C3, C7e C14. Conclusão: O infliximabe interferiu na cicatrização da ferida da parede abdominal com diminuição da força de ruptura na fase inflamatória e proliferativa.

Descritores: Anitcorpos Monoclonais. Parede Abdominal. Cicatrização de Feridas. Ratos.

¹Research performed at the Laboratory of Experimental Surgery, Medical School, University of Brasilia, Brazil.

Introduction

Infliximab is an IgG1-class human/murine chimeric monoclonal antibody, which binds with affinity to soluble and transmembranal forms of TNF- α , but not to lymphotoxin (TNF- β)¹. Lnfliximab inhibits the functional activity of TNF- α in several types of *in vitro* bioassays²⁻³. In *in vivo* assays, infliximab quickly forms stable complexes with human TNF- α , a process parallel to the loss of TNF- α bioactivity³⁻⁴.

Infliximab is effective in the induction and maintenance of the treatment of active Crohn's disease and the first biological component approved for its treatment, with limitations regarding the immunogenicity aspect. In some cases, the development of anti-infliximab antibodies, immediate or late hypersensitivity reactions and autoimmune phenomena caused by its murine fraction may occur, impairing its effectiveness or the continuity of the treatment⁵⁻⁶.

TNF- α , produced by the endothelial cells and monocytes, is an inflammatory mediator, active in the in margination and cytotoxicity of polymorphonuclear cells, in the synthesis of collagen and it also provides metabolic substrate for the healing of wounds during the inflammatory phase¹.

Although anomalous inflammation is unhealthy in arthritis, psoriasis and uveitis, it is important for the healing of wounds, and according to Carrico, "There is no healing without inflammation" ⁷.

Drugs with anti-inflammatory activity, steroids or not, have aroused the interest of researchers, because of their potential interference in the healing process⁸⁻¹².

Infliximab, used in the treatment of several diseases, reduces the pharmacological activity of TNF- α^{3-4} and because it is an inflammation and collagen deposition moderator, it may be assumed that the tensile strength of wounds is altered in animals treated with infliximab, similarly to what happens with diclofenac sodium^{8,13} and other anti-inflammatory agents.

Clinical studies have reported impaired healing as an undesirable effect of infliximab¹, but another study suggests better healing of chronic wounds with the topical use of infliximab¹⁴; however, no studies on the possible effects of infliximab on the tensile strength in the healing of wounds have been found.

Methods

This research was performed at the Laboratory of Experimental Surgery, Faculty of Medicine, University of Brasilia after the approval of the Ethics Committee on Animal Use (CEUA) of the Institute of Biological Sciences (ICB). The experimental surgical procedures were performed in accordance with ethical principles of the Brazilian College of Animal Experimentation (COBEA).

Animal experimentation

Sixty Wistar healthy male rats, *Rattus norvegicus*, with initial body weight between 215 and 390 g and 60 and 90 days

of age, provided by the Laboratorio Bioagri Ltda., Planaltina, DF were randomly divided into two groups of 30 animals: experimental group (E) was treated with infliximab and control group (C) received placebo.

Experimental design

Group E animals received a single subcutaneous 5mg/Kg dose of infliximab 48h before the operation and group C animals received an equivalent dose of 0.9%NaCl. The drug (infliximab), presented in 100 mg flask of lyophilized powder was dissolved in 10 ml of distilled water^{1,6}. Then, the solution was diluted in 90ml of 0.9% NaCl solution, reaching a total volume of 100 ml.

Groups E and C were divided into six subgroups of ten animals each, named E3, E7 and E14 and C3, C7, C14, corresponding, respectively, to the 3rd, 7th and 14th postoperative days, which would be submitted to reoperation and euthanasia. The distribution was random, performed by simple allotment without replacement, one by one, with six similar tags identified by acronyms E3, C3, E7, C7, E14 and C14.

The operations were performed 48 hours after the animals received the medication or placebo, after a preoperative fasting period of six hours. Anesthesia was performed with 10 mg / kg xylazine associated to 100 mg / kg, ketamin, intramuscularly administered in the medial side of the right thigh of the animal 15,16. The surgical instrument was cleaned, disinfected with a 2% glutaraldehyde solution before each operative session. The surgical procedures were performed by the same surgeon, using aseptic technique and obeying the following steps adopted by Oliveira 17: Immobilization of the animal on a wooden plate in dorsal position and fixation of its paws with adhesive tape, trichotomy of the anterior abdominal wall, asepsis of the abdominal skin with iodine-polyvinylpyrrolidone solution and alcohol at 70%, intermediate 4 cm laparotomy at 1 cm from the genitalia.

Synthesis of the abdominal wall into two levels: the first with continuous simple suture including the peritoneum, muscle and aponeurosis in the intermediate line with 5-0 polypropylene suture, and the second with 5-0 polypropylene continuous suture using the Greek technique on the skin, performing a 6-0 polypropylene suture with a 1.5 cm cylindrical needle (Figure 1).

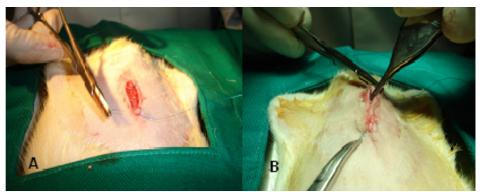

FIGURE 1 - Synthesis of the abdominal wall with continuous suture of the aponeurotic muscle with 6-0 polypropylene suture (**A**) and using the Greek technique with the same type of suture (**B**)

In reoperations performed on the $3^{\rm rd}$, $7^{\rm th}$ and $14^{\rm th}$ postoperative days, a segment of 6cm x 4cm of the anterior abdominal wall of each animal containing the surgical wound in its central portion was resected (Figure 2). Then, the abdominal vena cava was exposed and punctured and 1 ml of blood was collected for TNF- α determination.

The segment of the abdominal wall was prepared for the removal of a 6 cm x 2 cm strip (Figure 2) and which was fixed by its edges on the staffs of the force dynamometer with the line of

suture equidistant from the fixation points. The rupture test rate was 25 mm / min and the rupture value was expressed in Newton (N). The force dynamometer was gauged before each series of measures and the evaluation was performed through computerized analysis of the data obtained in a constant force tensiometer with tension capacity of 2,500N in a vertical assay machine Versa Test (Mecmesin Versa ® Test, United Kingdom) coupled with digital dynamometer AGF (Panambro Indústria Técnica S.A. SP).

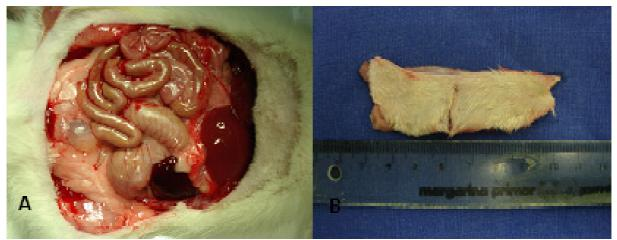

FIGURE 2 – The anterior abdominal wall containing the surgical wound was removed to the center (A) and the segment was prepared (B) to be fixed by its extremities in the dynamometer staffs

TNF-α quantification

One ml of blood, collected by puncture of the inferior vena cava, was placed in a microtube (Microtimer TM) with gel for separation and was centrifuged for 5 minutes at 4000 rpm at room temperature and the serum transferred to another microtube (Ependorf TM) and stored at -80°C. The quantitative dosage of TNF- α in the serum of rats was performed through immunoenzymatic assay - Instant ELISA according to protocol adopted by Freitas 18, using an ELISA Kit specific for rats (IBL® Immuno-Biological Laboratories Co. Ltd. Gumma, Japan).

A panel of randomized serum samples from apparently healthy rats was tested for TNF- α , and a reference interval of values was obtained. The control samples were established from TNF- α concentrations of rats not submitted to surgical procedures. Standards and samples were run in the same test.

Statistical analysis

The results were submitted to statistical analysis for multiple comparisons, Tukey test, Mann-Whitney test and Student's t-test. The p<0.05 values were considered significant.

Results

Four animals, one from the control group and three from the experimental group, died of undetermined causes, being excluded and not replaced.

The minimum dose of infliximab adjusted according to the weight of the animal was 1.10 mg and the maximum dose was 1.95 mg (standard deviation 0.22, median 1.72). The average tensile strength found for animals in subgroups E3, E7, E14, C3, C7, C14 was 16.02, 18.69, 27.00, 27.63, 27.21, 29.15 N, respectively, where significant differences (p <0.05) between the values obtained in subgroups E3, inflammatory phase, and E7, proliferative phase, when compared two by two with C3 and C7 were observed (Figure 3 and Table 1).

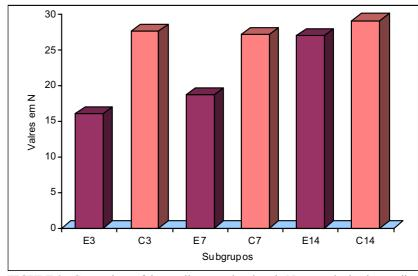

FIGURE 3 - Comparison of the tensile strength values in Newton obtained according to the experimental subgroup (E) composed of subgroups E3, E7, E14 and control group (C) composed of subgroups C3, C7 and C14

TABLE 1 - Tensile ru	pture strength of the abdomination	al wall surgical wound in the e	experimental group (E)	and in the control group (C)

			Standard	Standard	Confidence Interval 95%			
Groups	N	Mean	deviation		Lower limit		Maximum	Minimum
E3	10	16.02	4.60	1.45	12.73	19.31	10.07	27.78
E7	9	18.69	4.69	1.56	15.08	22.29	14.23	30.29
E14	8	27.00	8.89	3.14	19.56	34.44	13.14	42.38
C3	10	27.63	7.20	2.27	22.48	32.79	18.57	38.42
C7	9	27.21	5.40	1.80	23.06	31.37	18.84	34.43
C14	10	29.15	7.25	2.29	23.95	34.34	20.56	40.22

TNF- α values have not significantly changed with the surgical procedures except for subgroup E3, in which a significant decrease in the amount of TNF- α was observed, when compared with the other groups. When the TNF- α values of the experimental and control groups were compared with reference animals, it was

observed that group E3 did not present an increased TNF- α production, as occurred with the other groups. Comparing the groups with equal postoperative time, a significant difference (P = 0042) between groups C3 and E3 was found. No significant differences was observed for the other groups (Figure 4).

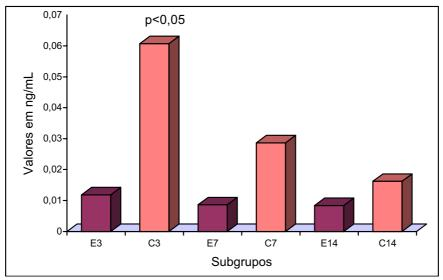

FIGURE 4 - TNF- α serum production in the experimental group (E3, E7 and E14) and in the control group (C3, C7 and C14)

In the analysis of the TNF- α levels and measured tensile strength, a moderate correlation was found (r = 0.4378)¹, when the values were submitted to the Pearson test (Table 2)

TABLE 2 - TNF-α values in ng / ml and tensile strength in N according to subgroups of animals treated with infliximab (E3, E7 and E17) and subgroups treated with placebo (C3, C7 and C14)

_	E3	E7	E14	C3	C7	C14
TNF-α	0,01177	0,008593	0,008359	0,06075	0,028605	0,01619
Tensil	16,02	18,69	27,01	27,63	27,21	29,15

 $^{^{1}}$ r = coefficient of Pearson

Discussion

The method used in this experiment proved to be of easy implementation and reproduction. However, one of the aspects that deserve special attention is that the manufacture of segments to be tested must be similar in width and length and the placement of the specimen in the strength dynamometer must occur so that the suture line is equidistant from the fixation points¹⁹.

The four deaths that occurred among animals from both experimental and control groups, without replacement, did not impair the study; the data were submitted to statistical tests.

Since the dose of infliximab was proportional to the weight of the animal, it was considered that its effect on the tensile strength of the wound healing was not influenced by the difference in weight between animals.

A perfect healing depends on physiological events including inflammation, angiogenesis and collagen deposition with consequent wound contraction triggered by mediators such as TNF- α . The suture dehiscences both of intestinal anastomosis and of surgical wound complications are involved in the genesis of infections and increased mortality and morbidity rates, hospital permanence and high costs; therefore, factors that inhibit the inflammatory mediators may have undesirable effects on the process of repairing and healing of wounds^{17,18,20}.

Studies have reported that some drugs with antiinflammatory or pro-inflammatory action, including diclofenac sodium^{8,13}, misoprostol¹⁷, alter the wound healing, interfering with inflammation and collagen deposition.

On the 3^{rd} day, the control group presented a significant higher level of detection of TNF- α , when compared to the experimental group. This result confirms that the drug was effective and therefore it was considered that possible effects of the administration of the drug would be related to the TNF- α inhibition.

This is consistent with the decrease in TNF- α levels in animals of the experimental group when compared to those of the control group with a significant difference between subgroups E3 and C3, what may explain the difference, also significant, of the tensile strength between the same subgroups, showing a relationship between the decrease on the tensile strength and TNF- α levels found in this study in relation to the inflammatory stage of healing. In the late stage of healing, collagen remodeling, and no influence on the abdominal wall wound healing was observed, unlike the results obtained by Freitas¹⁸ in a study on colonic anastomoses.

Infliximab is a potent TNF- α inhibitor that has, in addition to other indications, therapeutic action on Crohn's disease²¹, juvenile idiopathic arthritis²² and Behçet's disease²³, however, changes on the healing tensile strength are not among the undesired effects.

In this study, results have shown the occurrence of significant decrease on the wound healing tensile strength in animals treated with infliximab submitted to euthanasia on the 3rd and 7th post-operative days, contrary to what occurred with diclofenac sodium¹³, which caused a decreased in the rupture strength on the 7th and 14th days.

On the other hand, in chronic wounds¹⁴, proctitis²⁴ and skin fistulas²¹, infliximab presents favorable healing action, contrary to what occurred in this study with surgical wounds in

which healing by first intention was expected.

Similar studies measuring the tensile strength of colic anastomoses in rats treated with infliximab¹⁷ have reported results similar to the present study.

Conclusion

The infliximab interfered in the healing of abdominal wall wound of rats with decreased rupture strength in the inflammatory and proliferative phases.

References

- 1. Brasil. Ministério da Saúde. Agência Nacional de Vigilância Sanitária. Infliximabe. In: Compêndio de Bulas de Medicamentos. Brasília: Ed. ANVISA; 2004/2005.p.2330-44.
- 2. Knight DM, Trinh H, Le J, Siegel S, Shealy D, McDonough M, Scallon B, Moore MA, Vilcek J, Daddona P, et al. Construction and initial characterization of a mouse-human chimeric anti-TNF antibody. Mol Immunol. 1993;30(16):1443-53.
- 3. Siegel SA, Shealy DJ, Nakada MT, Le J, Woulfe DS, Probert L, Kollias G, Ghrayeb J, Vilcek Daddona PE. The mouse/human chimeric monoclonal antibody Ca2 neutralizes TNF in vitro and protects transgenic mice From cachexia and TNF lethality in vivo. Cytokine. 1995;7 (1):15-25.
- 4. Scallon BJ, Moore MA, Trinh H, Knight DM, Ghrayeb J. Chimeric anti-TNF-Alpha monoclonal antibody Ca2 binds recombinant transmembrane TNF-Alpha and activates immune effector functions. Cytokine. 1995;7(3):251-9.
- 5. Sandborn WJ. Optmizing anti-tumor necrosis factor strategies in inflamatory bowel disease. Curr Gastroenterol Rep. 2003;5(6):501-5.
- 6. Danese S, Semeraro, S, Armuzzi A, Papa A, Gasbarrini A. Biological therapies for inflammatory bowel disease: research drives clinics. Mini Rev Med Chem. 2006;6(7):771-84.
- 7. Carrico TJ, Mehrhof AI, Cohen IK. Biology of wound healing. Surg Clin North Am. 1984;64:721-32.
- 8. Sousa JB, Soares EG, Aprilli F. Effects of diclofenac sodium on intestinal anastomotic healing: experimental study on the small intestine of rabbits. Dis Colon Rectum. 1991;34(7):613-7.
- 9. Eubanks TR, Greenberg JJ, Dobrin PB, Harford FJ, Gamelli RL. The effect of different corticosteroids on the healing colon anastomosis and cecum in a rat model. Am Surg. 1997;63:266-9.
- 10. Sirimarco MT. Estudo comparativo dos efeitos de dois corticosteróides sintéticos, deflazacort e predinisona, na cicatrização de anastomoses colônicas de ratos [Doutorado]. Universidade de São Paulo: Faculdade de Medicina de Ribeirão Preto; 2000.
- 11. Gogia, PP. Clinical wound management. USA: Slack Incorporated; 1995.
- 12. Mantzoros I, Kanellos I, Angelopoulos S, Koliakos G, Pramateftakis, MG, Kanellos D, Zacharakis E, Zaraboukas T, Betsis D. The effect of insulin-like growth factor I on healing of colonic anastomoses in cortisone-treated rats. Dis Colon Rectum. 2006;49(9):1431-8.
- 13. Minossi JG, Leite CVS, Naresse LE, Rodrigues MAM, Angeleli AYO, Kobayasi S. Sodium diclofenac effect in abdominal wound healing in rats: histological, breaking strength e tissue collagen studies. Acta Cir Bras. 2001;16(3):146-54.
- 14. Streit M, Beleznay Z, Braathen LR. Topical application of tumor necrosis factor-alpha antibody infliximab improves healing of chronic wounds. Int Wound J. 2006;3(3):171-9.
- 15. Mezadri TJ, Tomáz VA, Amaral VLL. Animais de laboratório: cuidados na iniciação experimental. Santa Catarina: Editora da UFSC; 2004.
- 16. Lopes JV, Oliveira PG, Sousa JB, Báo SN, Takano GHS, Leal IIR. Histopathologic evaluation of the peritoneum exposed to heat shock: experimental study in rats. Acta Cir Bras. 2007;22(5):342-50. Available from URL: http://www.scielo.br/acb

- 17. Oliveira PG, Soares EG, Aprilli F. Infuence of misoprostol, a synthetic prostaglandin $\rm E_1$ analog, on the healing of colonic anastomoses in rats. Dis Colon Rectum. 1994;37(7):660-3.
- 18. Freitas LAM. Avaliação dos efeitos do anticorpo monoclonal, infliximabe, na cicatrização de anastomoses colônicas: estudo experimental em ratos. [Mestrado]. Brasília: Universidade de Brasília, Faculdade de Medicina; 2007.
- 19. Rossi LF, Ramos RR, Ely JB, Kestering DM, Soldi MS, Brum SPB, d'Acampora AJ. Considerations that may infl uence the result of trials assessing tensile strength in experimental surgery. Acta Cir Bras. 2007;22(6):73-7.
- 20. Oliveira PG, Sousa JB, Reys LGCV, Magalhães AV, Rabelo FS, Muniz KC. Effects of enoxaparin on the healing of abdominal wall in rats: study on breaking strength and histopatology. Acta Cir Bras. 2006;21(4):247-51. Available from URL: http://www.scielo.br/acb

- 21. Gonçalves CG, Coelho JCU, Amarante HMBS. Obstrução intestinal após uso de infliximabe no tratamento de fístula êntero-cutânea na doença de Crohn. Rev Col Bras Cir. 2005;32(4):223-4.
- 22. Martin P, Medeiros AC, Goldennstein-Schainberg C. The role of tumor necrois factor inhibitors in the treatment of junvenile idiopatic arthritis. Rev Bras Reumatol. 2006;46(2):126-33.
- 23. Souza AWS, Pileggi P, Hachbarth ET. Tratamento com infliximabe da doença de Behçet ativa. Rev Bras Reumatol. 2005;45(2):91-3.
- 24. van der Hagen SJ, Baeten CG, Soeters PB, Russel MG, Beets-Tan RG van Gemert WG. Anti-TNF-alpha (infliximab) used as induction treatment in case of active proctitis in a multistep strategy followed by definite surgery of complex anal fistulas in Crohn's disease: a preliminary report. Dis Colon Rectum. 2005;48(4):758-67.

Conflict of interest: none Financial source: none

Correspondence:

João Vieira Lopes SQN 202, Bl C/203 70832-030 Brasilia – DF Brazil joaolopes@unb.br

> Received: March 19, 2008 Review: May 21, 2008 Accepted: June 18, 2008

How to cite this article

Lopes JV, Freitas LAM, Marques RD, Bocca AL, Sousa JB, Oliveira PG. Analysis of the tensile strength on the healing of the abdominal wall of rats treated with infliximab. Acta Cir Bras. [serial on the Internet] 2008 Sept-Oct;23(5). Available from URL: http://www.scielo.br/acb

*Color figures available from www.scielo.br/acb